

Hide-and-Seek With Spindle-Cell-Component-Poor Metaplastic Thymoma

Review began 05/03/2024
Review ended 05/09/2024
Published 05/12/2024

© Copyright 2024
Ražanskienė et al. This is an open access article distributed under the terms of the Creative Commons Attribution License CC-BY 4.0., which permits unrestricted use, distribution, and reproduction in any medium, provided the original author and source are credited.

Gintarė Ražanskienė¹, Vilhelmas Landsbergis², Vytenis Bertašius^{3, 2}, Rimvydas Norvilas⁴, Ugnius Mickys^{1, 2}

1. National Center of Pathology, Vilnius University Hospital Santaros Klinikos, Vilnius, LTU 2. Faculty of Medicine, Vilnius University, Vilnius, LTU 3. Thoracic Surgery, Vilnius University Hospital Santaros Klinikos, Vilnius, LTU 4. Hematology, Oncology and Transfusion Medicine Center, Vilnius University Hospital Santaros Klinikos, Vilnius, LTU

Corresponding author: Gintarė Ražanskienė, gintare.baranauskaite@vpc.lt

Abstract

Metaplastic thymoma is a rare biphasic thymic tumor with indolent behavior and recurrent *YAP1::MAML2* gene rearrangement. Although the diagnosis of this tumor is usually straightforward based on hematoxylin and eosin (H&E) findings alone, cases with scant spindle-cell (“pseudosarcomatous stroma”) components can be easily confused with more commonly occurring type A thymoma. We present a case of metaplastic thymoma with a sparse stroma-like spindle-cell component, discussing its histological and immunohistochemical hints and drawing attention to the visual similarity to type A thymoma. This is also the first published case of metaplastic thymoma with associated psoriasis.

Categories: Pathology, Cardiac/Thoracic/Vascular Surgery, Dermatology

Keywords: islet-1, paraneoplastic syndrome, psoriasis, *yap1::maml2*, metaplastic thymoma

Introduction

Suster et al. first described the tumor, that we now call “metaplastic thymoma” in 1997, naming it “thymoma with pseudosarcomatous stroma” and stressing its biphasic pattern with peculiar cellular “stroma” [1]. While Suster et al. considered a stroma-like component to be reactive in nature, a subsequent study by Yoneda et al. [2] argued it to be a mesenchymal metaplasia of tumor cells, i.e., derived from the same neoplastic precursor as the epithelioid component. Nonetheless, Yoneda et al. called the tumor a “low-grade metaplastic carcinoma of the thymus,” on the ground of the slight to moderate cytologic atypia and the absence of organotypic features such as lobulated architecture, perivascular spaces, and intratumoral thymocytes [2]. In 2004, the WHO included the tumor in the new classification of thymic tumors under the name “metaplastic thymoma,” emphasizing its indolent behavior. We describe a case of metaplastic thymoma with scant stroma-like spindle-cell component. We discuss “pearls and pitfalls” differentiating in such scenarios with type A thymoma. This case is also the first published case of metaplastic thymoma with associated psoriasis.

Case Presentation

A 32-year-old male patient was referred to our hospital by a family doctor. He complained of nonpersistent heart palpitations and episodic shortness of breath. Prior medical history was unremarkable except for a compound odontoma, diagnosed 10 years ago, and scalp psoriasis, presented and diagnosed by a dermatologist eight years ago. He had no familial history of psoriasis or other skin diseases.

Chest radiograph revealed widening of the anterior mediastinum, and subsequent contrast-enhanced computed tomography (CT) scan showed a well-defined hypovascular homogeneously enhancing anterior mediastinum mass along the right border of the heart measuring over seven centimeters (Figure 1).

How to cite this article

Ražanskienė G, Landsbergis V, Bertašius V, et al. (May 12, 2024) Hide-and-Seek With Spindle-Cell-Component-Poor Metaplastic Thymoma. *Cureus* 16(5): e60136. DOI 10.7759/cureus.60136

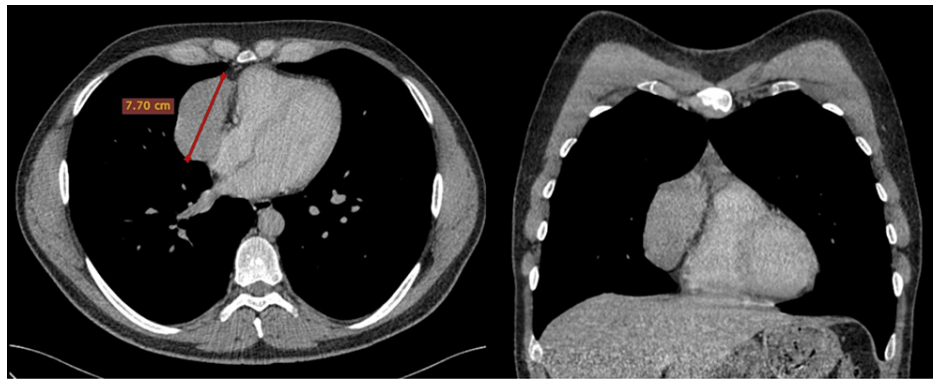

FIGURE 1: Axial and coronal contrast-enhanced CT

CT: Computed tomography

Axial and coronal contrast-enhanced CT: Well-defined hypovascular homogeneously enhancing anterior mediastinum mass along the right border of the heart.

A tru-cut core biopsy of the lesion was performed. Histologically, the tumor was mainly composed of solid sheets of medium-sized epithelioid cells with eosinophilic cytoplasm and oval bland nuclei without conspicuous nucleoli. Only a couple of intervening stroma-like bands were evident, composed of densely arranged cells with elongated, slightly wavy nuclei (Figure 2).

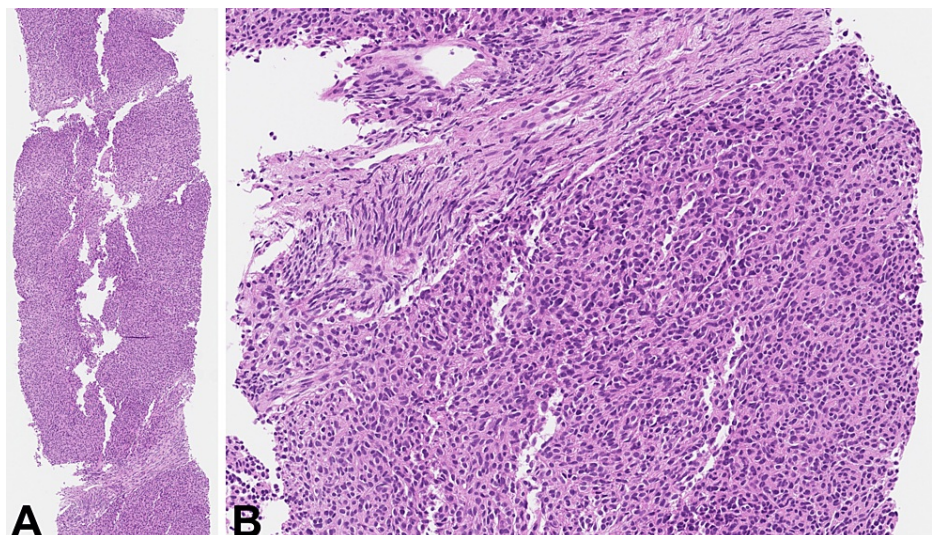

FIGURE 2: Biopsy core of the mass

H&E: Hematoxylin and eosin

The tumor demonstrates solid areas of epithelioid cells (A, H&E 40x). Intersecting the solid areas is a minor stroma-like component with densely arranged fibroblast-like cells (B, H&E 200x).

The tumor showed diffuse strong reaction for keratin AE1/AE3, Pax8, and Islet-1. Importantly, not only solid sheets of epithelioid cells showed positivity for keratin AE1/AE3 and Islet-1, focal positivity was evident in the minor stroma-like component, one of the key features that was primarily overlooked (Figure 3).

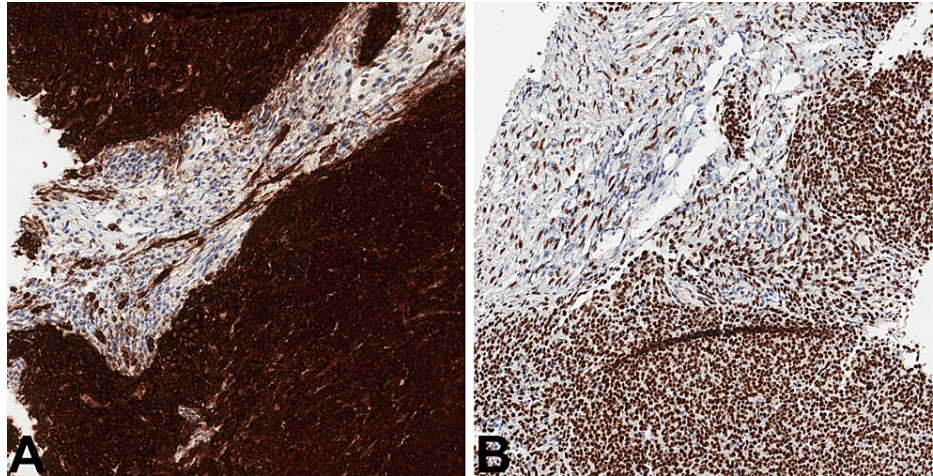

FIGURE 3: Immunohistochemical features of the tumor

Keratin AE1/AE3: Strong diffuse reaction in solid areas and focal weak staining in stroma-like component (A, 100x). Islet-1: Strong nuclear reaction in solid areas with oval nuclei as well as in stroma-like component with elongated, thin, wavy nuclei (B, 100x).

Tumor cells were negative for CD20, CD5, Sox-10, desmin, and α -smooth muscle actin. Only a couple of scattered lymphoid cells were terminal deoxynucleotidyl transferase (TdT) positive. The conclusion of the biopsy findings at that time was thymoma type A.

The patient underwent surgery, using a Cambridge Medical Robotics (CMR) Versius robotic system through the three ports accessing the right pleural cavity. The tumor was fragmented during the extraction from the pleural cavity. The postoperative period was uneventful. Grossly, the tumor appeared as a firm, well-circumscribed, encapsulated mass with grey-to-yellow cut surface. On microscopic evaluation, the tumor showed fusing ribbonlike structures, composed of bland epithelioid or short spindle cells (thymoma type A-like) with darker or focally lighter eosinophilic cytoplasm, giving a “3D impression” (Figure 4).

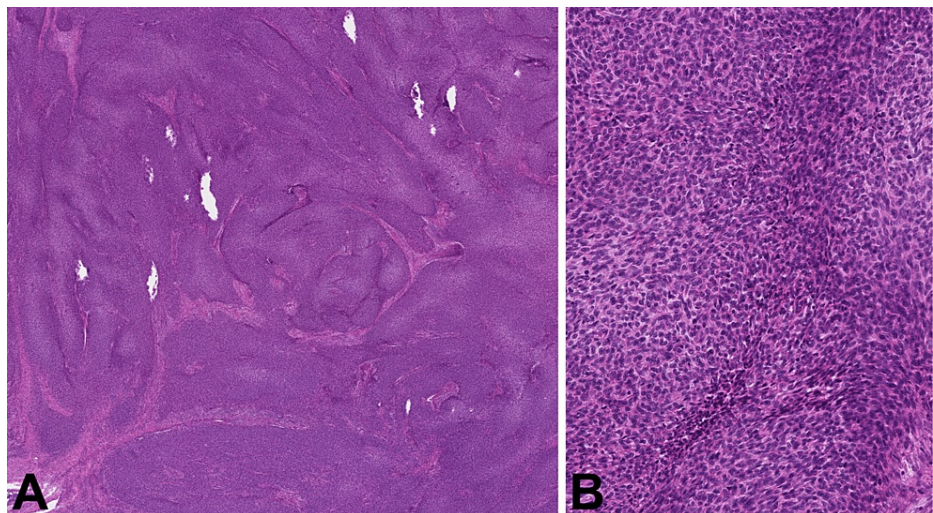

FIGURE 4: Histological pattern and cytology of the tumor

H&E: Hematoxylin and eosin

Fusing ribbonlike structures (A, H&E 20x). Cytology of the predominant component: short bland spindle cells with different shades of cytoplasm, giving a “3D impression” (B, H&E 200x).

Accompanying these bands was a minor component, resembling odd-looking stroma with densely arranged, elongated, narrow nuclei and thin wavy collagen fibrils. The gradual transition between the two components was focally evident (Figure 5).

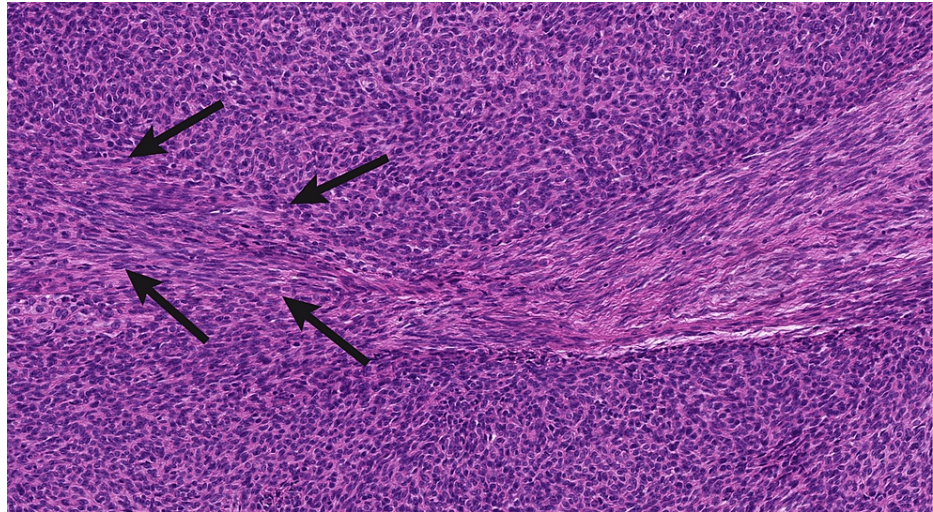

FIGURE 5: Interface between the two components of the tumor

H&E: Hematoxylin and eosin

Gradual transition (arrows) between the two components: thymoma type A-like component and stroma-like component with spindle cells resembling fibroblasts (H&E x200).

There were no necrosis or mitotic activity. Component of short spindle cells demonstrated diffuse strong positivity for keratin AE1/ E3, keratin 5/6, p63, and vimentin. It showed no expression of cluster of differentiate 20 (CD20), epithelial membrane antigen (EMA) and α -smooth muscle actin. Stroma-like component showed strong positivity for vimentin, faint positivity for EMA, as well as focal positivity for α -smooth muscle actin and keratin AE1/AE3 (Figure 6).

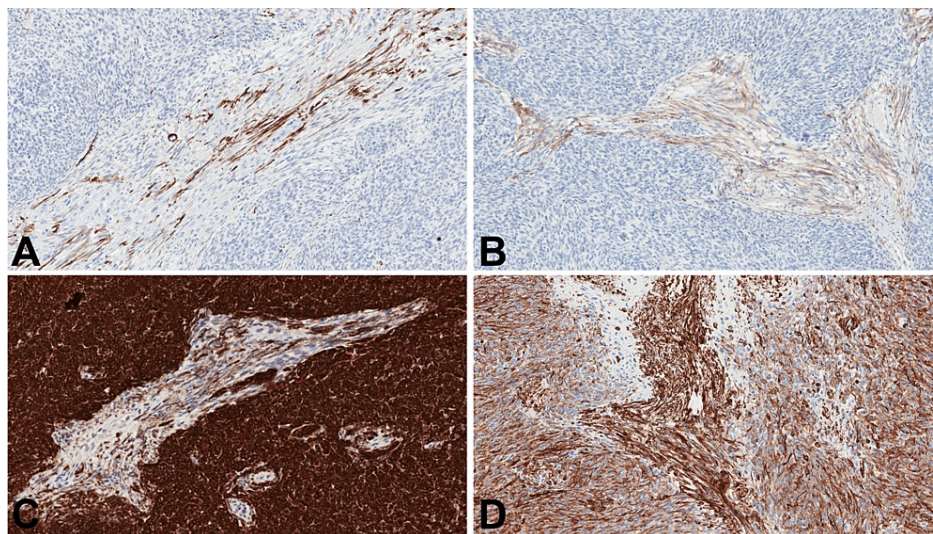

FIGURE 6: Immunophenotype of the resected tumor

Immunostaining for α -smooth muscle actin focally positive in the stroma-like component and negative in the predominant component (A, 100x). Likewise, focal positivity for EMA in the stroma-like component and negative reaction in the predominant component (B, 100x). Same as in the biopsy, reaction for keratin AE1/AE3 was diffuse and strong in the predominant component and focal/weak in the stroma-like component (C, 100x). Reaction for vimentin was diffuse in both of the components, being slightly more intense in the stroma-like component (D, 100x).

TdT-positive thymocytes were absent, except for small areas of the residual thymic tissue at the periphery of the tumor. Ki67 proliferation index was only up to 2%. Finally, to prove the diagnosis of metaplastic thymoma, we performed targeted RNA sequencing, using TruSight RNA Pan-Cancer gene panel (Illumina, San Diego, CA, USA). Sequencing data analysis revealed an in-frame fusion between exon 1 of the YAP1 gene and exon 2 of the MAML2 gene on chromosome 11. The postoperative period was uneventful. Interestingly,

during his first follow-up a month after the operation, the patient stressed that his psoriatic lesions of the scalp had cleared up completely without any specific treatment.

Discussion

The proportion of stroma-like components in metaplastic thymoma may vary significantly [3]. Our case represents the spindle-cell-poor end of the spectrum, making it quite challenging to come up with the right diagnosis. The main diagnostic pitfall in this scenario would be the type A thymoma. The major hint leading to the correct diagnosis should be the unusual “stroma” with dense fibroblast-like cells, regardless of its proportion in the tumor. Another histological difference between the two types is the scattered thymocytes in type A thymoma which is typically lacking in the metaplastic type [4]. An unusual immunomarker expression in the stroma-like component, such as EMA, keratin, and Islet-1 could also be helpful. Islet-1 is normally expressed in the thymic epithelium as well as in thymic epithelial tumors (TET)[5]; therefore, Islet-1 expression in the stroma-like component supports its epithelial nature.

A number of recurrent molecular aberrations in TET have already been identified, making molecular studies for TET a diagnostically important tool. Intriguingly, most of the recurrent gene fusions in TET involve mastermind-like transcriptional coactivator 2 (MAML2) gene, namely, MAML2::CRTC1 in mucoepidermoid carcinoma, MAML2::KMT2A in a subset of B2 and B3 thymomas, and importantly regarding the current case, YAP1::MAML2 in metaplastic thymoma [4]. Zhao et al. in their study of 17 metaplastic thymoma cases proved that YAP1::MAML2 rearrangement is found in both epithelioid and spindle cell components, which again confirms the neoplastic origin of the spindle cell/stroma-like component [6].

Paraneoplastic psoriasis has only been described in a couple of cases regarding thymic tumors [7-8]. The prototypical paraneoplastic syndrome associated with thymoma is myasthenia gravis (MG), with occurrence of 30%-50% in thymoma patients generally [9]. Yet, only few reports of metaplastic thymoma with MG have been published [10,11]. MG and other thymic tumor-related paraneoplastic syndromes are thought to be triggered by autoreactive CD4+ T and a reduced level of regulatory T cells, as a consequence of disordered thymopoiesis inside the tumor [12]. Findings of the earlier mentioned that MG associated metaplastic thymoma cases are conflicting, while one of the cases demonstrated the usual thymocyte-depleted histology [10], and the other case exhibited unusual intratumoral TdT+ lymphocytic accumulation [11]. As well as the former, our case showed TdT-positive lymphocytes only in the residual thymic tissue; hence, there was no thymopoiesis inside the tumor.

Conclusions

This case demonstrates a rare histological presentation of metaplastic thymoma with scant stroma-like component, resembling a more commonly encountered type A thymoma. Regardless of the minute amount, the unusually high cellularity with fibroblast-like cytology of the odd-looking “stroma” and a specific immunophenotype should hint at this rare type of thymoma.

Additional Information

Author Contributions

All authors have reviewed the final version to be published and agreed to be accountable for all aspects of the work.

Concept and design: Gintarė Ražanskienė, Vytenis Bertašius, Ugnius Mickys

Acquisition, analysis, or interpretation of data: Gintarė Ražanskienė, Vilhelmas Landsbergis, Rimvydas Norvilas

Drafting of the manuscript: Gintarė Ražanskienė, Vilhelmas Landsbergis

Critical review of the manuscript for important intellectual content: Vytenis Bertašius, Rimvydas Norvilas, Ugnius Mickys

Supervision: Ugnius Mickys

Disclosures

Human subjects: Consent was obtained or waived by all participants in this study. **Conflicts of interest:** In compliance with the ICMJE uniform disclosure form, all authors declare the following: **Payment/services info:** All authors have declared that no financial support was received from any organization for the submitted work. **Financial relationships:** All authors have declared that they have no financial relationships at present or within the previous three years with any organizations that might have an interest in the submitted work. **Other relationships:** All authors have declared that there are no other relationships or activities that could appear to have influenced the submitted work.

Acknowledgements

The authors would like to thank Dr. Jonas Ražanskas (Vilnius University Hospital Santaros Klinikos), for the CT scan image of the case.

References

1. Suster S, Moran CA, Chan JK: Thymoma with pseudosarcomatous stroma: report of an unusual histologic variant of thymic epithelial neoplasm that may simulate carcinosarcoma. *Am J Surg Pathol.* 1997, 21:1316-23. [10.1097/00000478-199711000-00006](https://doi.org/10.1097/00000478-199711000-00006)
2. Yoneda S, Marx A, Heimann S, Shirakusa T, Kikuchi M, Müller-Hermelink HK: Low-grade metaplastic carcinoma of the thymus. *Histopathology.* 1999, 35:19-30. [10.1046/j.1365-2559.1999.00691.x](https://doi.org/10.1046/j.1365-2559.1999.00691.x)
3. WHO Classification of Tumours Online. Accessed: December 19, 2023: <https://tumourclassification.iarc.who.int/welcome/>.
4. Roden AC: The role of gene fusions in thymic epithelial tumors. *Cancers (Basel).* 2023, 15:5596. [10.3390/cancers15235596](https://doi.org/10.3390/cancers15235596)
5. Xiang Y, Malik F, Zhang PJ: Islet-1 is differentially expressed among neuroendocrine and non-neuroendocrine tumors and its potential diagnostic implication. *Int J Surg Pathol.* 2023, 31:1294-301. [10.1177/10668969231157319](https://doi.org/10.1177/10668969231157319)
6. Zhao J, Zhao R, Xiang C, Shao J, Guo L, Han Y: YAP1-MAML2 fusion as a diagnostic biomarker for metaplastic thymoma. *Front Oncol.* 2021, 11:692283. [10.3389/fonc.2021.692283](https://doi.org/10.3389/fonc.2021.692283)
7. Mix L, Knoll M, Häring MF, et al.: Case report: paraneoplastic psoriasis in thymic carcinoma. *Front Oncol.* 2023, 13:1218517. [10.3389/fonc.2023.1218517](https://doi.org/10.3389/fonc.2023.1218517)
8. Liu L, Zhang J, Wang G, Guo C, Chen Y, Huang C, Li S: Surgical treatment is effective in treating thymoma accompanied with non-myasthenia gravis autoimmune diseases: a single-center clinical experience. *Scand J Surg.* 2021, 110:420-6. [10.1177/1457496920964337](https://doi.org/10.1177/1457496920964337)
9. Cacho-Díaz B, Salmerón-Moreno K, Lorenzana-Mendoza NA, Texcocano J, Arrieta O: Myasthenia gravis as a prognostic marker in patients with thymoma. *J Thorac Dis.* 2018, 10:2842-8. [10.21037/jtd.2018.04.95](https://doi.org/10.21037/jtd.2018.04.95)
10. Vega Prado I, Shymansky J, Apte A, Mortman K, Kaminski HJ, Barak S: A rare case of metaplastic thymoma presenting with myasthenia gravis. *Int J Surg Pathol.* 2024, 32:155-9. [10.1177/10668969231168344](https://doi.org/10.1177/10668969231168344)
11. Tajima S, Yanagiya M, Sato M, Nakajima J, Fukayama M: Metaplastic thymoma with myasthenia gravis presumably caused by an accumulation of intratumoral immature T cells: a case report. *Int J Clin Exp Pathol.* 2015, 8:15375-80.
12. Evoli A, Lancaster E: Paraneoplastic disorders in thymoma patients. *J Thorac Oncol.* 2014, 9:S143-7. [10.1097/JTO.0000000000000300](https://doi.org/10.1097/JTO.0000000000000300)