

# Deep Learning Methods for Glaucoma Identification Using Digital Fundus Images

Sandra VIRBUKAITĖ, Jolita BERNATAVIČIENĖ

Vilnius University, Institute of Data Science and Digital Technologies, Akademijos st. 4,  
Vilnius, Lithuania

`sandra.virbukaite@mif.vu.lt`, `jolita.bernataviciene@mif.vu.lt`

**Abstract.** In this survey we analyzed the literature, evaluated the methods for glaucoma identification and identified the main issues faced by other researchers. From the literature it is observed that most of the computer aided diagnosis (CAD) tools for identification of pathological changes in eye fundus are in the early stage of development. The accuracy of glaucoma classification achieved by different methods ranges from 87.50% to 99.41%. However, the classification results are obtained with different data sets and different quality images. Therefore, the further research would be needed to create an algorithm using a data set contained of wider range and various quality images. Also, it is necessary to estimate the advantages and disadvantages of the existing methods and to compare the obtained classification results under the same conditions of experiments.

**Keywords:** Glaucoma, Fundus Images, Neural Networks

## 1 Introduction

Glaucoma ranks second among the most common eye diseases in the world, with approximately 60 million cases reported worldwide in 2010, the number of affected patients is forecasted to increase up to about 80 million by 2020 (Quigley et al., 2006) and 111.8 million by 2040 (Tham et al., 2014). Glaucoma is an eye disease in which the pressure inside the eye increases, the field of view narrows, the optic nerve begins to atrophy and vision decreases. Prolonged increase in intraocular pressure (IOP) damages the nerve fibers in the eye and the optic nerve, resulting in a narrowing of the field of view and impaired vision (Gayathri et al., 2014). The pressure in a healthy eye can be 10-20 mmHg, although it can vary from person to person (Albert, 2018). The optic nerve begins at the optic disk (OD), which is 1.5 mm in diameter, bright yellow, round disc-shaped with a recess in the center (Wu et al., 2019), (Albert, 2018). The optic nerve spreads nervous impulses between the retina and brain. The place of the retina where

the optic nerve begins is called the optic nerve head (ONH). A complete ocular examination is necessary for an accurate diagnosis of glaucoma. To measure intraocular pressure, a test called tonometry is performed. However, intraocular pressure is constantly changing. For some people with glaucoma, the pressure in the eye may be normal. Glaucoma of any type, in addition to elevated intraocular pressure, is characterized by glaucoma depression and atrophy of the optic disc and typical eye changes (Hirota et al., 2020). Together with the optic disc (OD), the fovea (FOV) is also an important anatomical landmark on the posterior pole of the retina. The fovea is a depression in the inner retinal surface, the photoreceptor layer of which is entirely cones and which is specialized for maximum visual acuity. The fovea is responsible for sharp central vision and is located in the center of a darker area (Niemeijer et al., 2009). Another important parameter in detecting the glaucoma is cup to disk ratio (CDR) (Gayathri et al., 2014). The bigger the ratio, the more empty space there is in the nerve head. That space may be left behind when nerve cells die. The severity of the glaucoma increases according to the increase of the CDR. Most healthy persons in the population have average a cup to disc ratio of about 0.3. A mild glaucoma, a moderate glaucoma and a severe glaucoma might have a CDR of 0.4, 0.5–0.7, above 0.7 accordingly. The mild glaucoma is the slowest form of the disease. Changes in peripheral vision are not noticeable. A moderate glaucoma is primarily caused by a decrease in the visual field already in the peripheral regions. Visual function is significantly reduced, resulting in reduced efficiency (Acharya et al., 2015). To determine if a person has signs of glaucoma or not, a glaucoma risk index (GRI) can be helpful. In (Mookiah et al., 2012) and in (Acharya et al., 2015) have been proposed the GRI calculation based on significant features and according to the selected method for the features extraction, the range of GRI might be different. In (Mookiah et al., 2012) have been calculated the GRI  $33.159 \pm 0.012$  for normal and  $4.701 \pm 0.003$  for glaucoma classes adapting HOS and DWT features while in (Acharya et al., 2015) have been combined the ranked features extracted from the Gabor transform coefficients and calculated the GRI  $8.68 \pm 1.67$  for normal class and  $4.84 \pm 2.08$  for glaucoma.

To avoid the unpleasant and irreversible effects of glaucoma, it is necessary to visit eye doctors prophylactically and have vision tests performed (Raghavendra et al., 2018). Various tests are needed to accurately diagnose glaucoma. Because primary glaucoma is asymptomatic, it is difficult to detect in its early stage. In (Hirota et al., 2020) have been described the variability of rim width (RW), optical disk margin (DM) and rim margin (RM) and the complexity of the handcrafted process to find rim thinning. The detection of rim thinning in severe glaucoma case ( $CDR \geq 0.7$ ) was successful for 1 of the 5 clinicians only.

Therefore, computer aided diagnosis (CAD) tools have recently become an important object of researchers that are already working on the development of the CAD tools to be used by ophthalmologists in diabetic retinopathy, blood vessel changes, myopia, hypertomy identification (Stabingis et al., 2017), (Stabingis et al., 2018). In parallel, the CAD tools for glaucoma identification are in development phase as well. The CAD tools use digital fundus images (Figure 1.) that are captured using a fundus camera and help to identify the retinal health using different computational algorithms (Raghavendra et al., 2018). The key diagnostic parameters for the automated detection of glaucoma are:

- Cup to Disk Ratio (CDR);
- Optic Disk (OD);
- Optic Nerve Head (ONH);
- The Fovea (FOV).



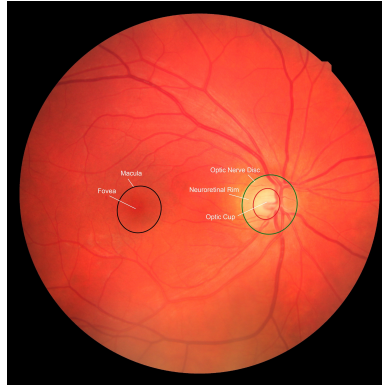

**Fig. 1.** Major structures of the optic nerve head. Eye fundus image of suspected glaucoma case.

## 2 Glaucoma detection process using digital fundus images

The process of the automatic diagnosis of glaucoma can be divided into 5 stages such as image preprocessing, image segmentation, features extraction, image classification and performance analysis. These stages are described in more detail in the following subsections.

### 2.1 Image preprocessing

The ultimate goal of the preprocessing step is to increase the image quality. The proposed preprocessing methods include:

- Contrast filter to highlight various defects (Hirota et al., 2020);
- Histogram equalization to increase contrast of the image (Mookiah et al., 2012), (Acharya et al., 2015);
- Dimensionality reduction (Raghavendra et al., 2019);
- Various filters (Gaussian filter (Niemeijer et al., 2009), Wavelet (low-pass and high-pass) filter (Gajbhiye et al., 2015), row spectrum filter, gray-scale morphological filter (Niemeijer et al., 2009) and etc.) to improve the accuracy of feature detection;
- Vessel deformation definition (Matsopoulos et al., 2008);
- The gradient magnitude of the red plane of the image calculation (Niemeijer et al., 2009);
- Any low frequency gradients over the image removal (Acharya et al., 2015);
- The morphological operations for the edges detection (Niemeijer et al., 2009).

## 2.2 Image segmentation

Image segmentation divides a digital image into several segments to simplify an image for the further analysis. Segmentation in digital fundus images incorporates:

- Geometric parameter model to detect the vessel centerlines (Matsopoulos et al., 2008);
- Hough transform to identify the margin of the Optic Disc (Niemeijer et al., 2009);
- Probability maps for the Optic Disc center localization (Niemeijer et al., 2009);
- Template based method (Niemeijer et al., 2009);
- Label-Preserving transformations and dropout to avoid the over-fitting on images (Chen et al., 2015).

## 2.3 Features extraction

Feature extraction stage selects variables into feature which makes the diagnosis easier during classification. Various methods such as Gabor transform (Acharya et al., 2015), Discrete Wavelet Transform (DWT) (Mookiah et al., 2012), (Matsopoulos et al., 2008), High Order Spectra (Mookiah et al., 2012), Hierarchical feature extractor (Mitra et al., 2018), (Raghavendra et al., 2018), autoencoder (Raghavendra et al., 2019) have been proposed for the features extraction. The main features used to determine glaucoma are:

- Mean (Mitra et al., 2018), (Chen et al., 2015), (Gajbhiye et al., 2015), (Matsopoulos et al., 2008), (Acharya et al., 2015);
- Variance (Mitra et al., 2018), (Chen et al., 2015), (Acharya et al., 2015);
- Median (Mitra et al., 2018);
- Rim margin coordinates of OD (Mitra et al., 2018);
- Image pixel values (Mitra et al., 2018), (Chen et al., 2015), (Matsopoulos et al., 2008), (Raghavendra et al., 2019);
- Higher order moments (Gajbhiye et al., 2015), (Acharya et al., 2015);
- Skewness (Acharya et al., 2015);
- Kurtosis (Acharya et al., 2015);
- Energy (Acharya et al., 2015), (Gayathri et al., 2014);
- Entropy (Acharya et al., 2015);
- Standard deviation (Niemeijer et al., 2009);
- Latency space parameters extracted by the autoencoder (Raghavendra et al., 2019).

## 2.4 Image classification

Classification step classifies images into normal or glaucoma classes according to a individual criterion defined in each classifier. Based on the features extracted from the retinal image the classification procedure is run by classifiers:

- Convolutional Neural Network (CNN) (Mitra et al., 2018), (Chen et al., 2015), (Raghavendra et al., 2018);
- Support Vector Machine SVM (Gajbhiye et al., 2015), (Mookiah et al., 2012), (Acharya et al., 2015);
- k-Nearest neighbour (Matsopoulos et al., 2008), (Niemeijer et al., 2009);
- Naive Bayesian (NB) (Acharya et al., 2015), (Gayathri et al., 2014);
- Artificial Neural Network (ANN) (Matsopoulos et al., 2008), (Gayathri et al., 2014);
- Sparse Autoencoder (Raghavendra et al., 2019).

## 2.5 Performance evaluation

The parameter *General Accuracy*, the measures *Specificity*, *Sensitivity*, *Area Under Curve*, *Positive Predicted Value*, *Precision* and *Glaucoma Risk Index* are the main performance evaluation criteria to estimate the accuracy of the glaucoma identification algorithm. More details are described by (Singh et al., 2019).

## 3 Literature Survey

From the literature it is observed that most of the algorithms (Table 1.) for the automated detection of glaucoma apply feature extraction and classification techniques. The Higher Order Spectra (HOS) (Mookiah et al., 2012), the Discrete Wavelet Transform (DWT) (Mookiah et al., 2012), (Matsopoulos et al., 2008), the Gabor transform (Acharya et al., 2015) and etc. are the feature extraction techniques. k-Nearest Neighbor (k-NN) (Matsopoulos et al., 2008), (Niemeijer et al., 2009), Support Vector Machine (SVM) (Gajbhiye et al., 2015), (Mookiah et al., 2012), (Acharya et al., 2015), Convolutional Neural Network (CNN) (Mitra et al., 2018), (Chen et al., 2015), (Raghavendra et al., 2018), Artificial Neural Network (ANN) (Matsopoulos et al., 2008), (Gayathri et al., 2014) and etc. are used to predict the classes. The architecture of the highest accuracy achieved algorithms is detailed in Table 2.

Table 1. The recent methods proposed for the automated glaucoma detection.

Author	Problem & Region of Interest	Method	Features	Performance
(Mitra et al., 2018)	OD localization for glaucoma analysis from retinal fundus image	CNN + k-means clustering	Latent space from CNN	Acc: 99.05% MESSIDOR Acc: 98.78% Kaggle Acc: 99.41% DRIVE Acc: 98.37% STARE
(Chen et al., 2015)	Classification of fundus images for OD localization	CNN	Features extracted from fundus images using CNN	AUC: 0.831 ORIGA AUC: 0.887 SCES
(Gajbhiye et al., 2015)	Classification of fundus images for ONH localization	SVM	Wavelet and Moment features	Acc: 98.33% RIM-1 R2 Sen: 100.00% RIM-1 R2 Spe: 96.67% RIM-1 R2
(Matsopoulos et al., 2008)	Classification of fundus images for OD localization	ANN + k-NN + Self-organizing map	Discrete Wavelet features using DWT	Acc: 87.50% EGPS Sen: 85.70% EGPS Spe: 88.90% EGPS

Author	Problem & Region of Interest	Method	Features	Performance
(Raghavendra et al., 2019)	Classification of fundus images for CDR localization	Sparse Autoencoder + Soft-max regression	Features extracted from Autoencoder	Acc: 95.30% KMC Spe: 98.30% KMC P: 96.76% KMC
(Raghavendra et al., 2018)	Classification of fundus images for CDR localization	CNN + Linear discriminant analysis	Latent space from CNN	Acc: 98.13% KMC Spe: 98.30% KMC Sen: 98.00% KMC PPV: 98.79% KMC
(Gayathri et al., 2014)	Classification of fundus images for ONH localization	MLP and BPNN + ANN + NB	Wavelet Energy features	Acc: 89.60% Hospitals database
(Acharya et al., 2015)	Classification of fundus images for ONH localization + GRI evaluation	SVM	23 features extracted using Gabor transform	Acc: 93.10% KMC Sen: 89.75% KMC Spe: 96.20% KMC  GRI for normal class: $8.68 \pm 1.67$ GRI for glaucoma class: $4.84 \pm 2.08$
(Niemeijer et al., 2009)	Classification of color fundus images for OD and FOV localization	k-NN	Features extracted using Gaussian filter	Acc: 93.0% for the optic disc, Abràmoff and Suttorp-Schulten, 2005  Acc: 89.0% for the fovea Abràmoff and Suttorp-Schulten, 2005
(Mookiah et al., 2012)	Classification of fundus images for ONH localization + GRI evaluation	SVM	13 Features extracted using HOS and DWT	Acc: 95.00% KMC Sen: 93.33% KMC Spe: 96.67% KMC PPV: 96.97% KMC  GRI for normal class: $33.159 \pm 0.012$ GRI for glaucoma class: $4.701 \pm 0.003$

\* Acc - Accuracy, Sen - Sensitivity, Spe - Specificity, AUC - Area under curve, PPV - Positive Predicted Value, P - Precision, CNN - Convolutional Neural Network, SVM - Support Vector Machine, ANN - Artificial Neural Network, k-NN - k-Nearest Neighbour, MLP - Multilayer Perceptron, BPNN - Back Propagation Neural Network, NB - Naive Bayes, HOS - Higher Order Spectra, DWT - Discrete Wavelet Transformation.

The detailed review of the recent studies in glaucoma diagnostic parameters localization (Table 1.) has shown that the accuracy of the classification varies depending on the data set. The overall achieved classification accuracy ranges from 87.50% to 99.41%. Although the researchers are working on algorithms creation but it is very difficult to summarize and compare the results due to the use of different data sets. Analyzing the data sets on a case-by-case basis the advantages, compared to regular classifiers, are shown by neural networks:

- CNN does not include the preprocessing stage that might influence the performance accuracy (Raghavendra et al., 2018);
- CNN is able to extract the features automatically so a lot of computational time and memory are saved (Raghavendra et al., 2018);
- CNN does not require the image segmentation as it is powerful to provide the significant features for the normal and glaucoma subjects description (Raghavendra et al., 2018);
- CNN can process even on less quality images (Mitra et al., 2018);
- CNN process on the entire image and encodes valuable information about the various features (Mitra et al., 2018);
- As the CNN process on the full image during training, it is able to generate a completely new dataset (Mitra et al., 2018);
- Adjusting the depth and size of the latent space results in an ever-changing dimension and ever-changing properties. The CNN is able to extract these properties from which the classification result is obtained (Stabingis et al., 2017);
- Autoencoders can select features serving as input for succeeding layers instead of considering the image as a whole.

As the neural networks have shown a remarkable advantages, we decided to analyse the architecture of the recent proposed methods (Table 2.).

Table 2. Neural networks for automated glaucoma detection.

Author	Method & Architecture	Performance
(Mitra et al., 2018)	CNN, 24 layers of Batch Normalization, Convolutional and Max Pooling surfaces	Acc: 99.05% Kaggle Acc: 98.78% MESSIDOR
(Chen et al., 2015)	CNN, 6 layers of Convolutional and fully-connected layers. Rectified Linear Unit (ReLU)	AUC: 0.831 ORIGA AUC: 0.887 SCES
(Matsopoulos et al., 2008)	ANN, 3 layers of the Input layer, Hidden layer and the Output layer + Sigmoid activation function	Acc: 87.50% EGPS

Author	Method & Architecture	Performance
(Raghavendra et al., 2019)	Sparse Autoencoder, 2 layers of the Hidden layer and Soft-max layer	Acc: 95.30% KMC
(Raghavendra et al., 2018)	CNN, 18 layers of Convolutional layer and Max Pool layer. Logarithmic soft-max activation function	Acc: 98.13% KMC
(Gayathri et al., 2014)	ANN, Multilayer Perceptron of Input layer, 3 Hidden layers and Output layer	Acc: 97.60% Hospital database

\* Acc - Accuracy, AUC - Area under curve.

The neural networks used in latest studies are composed of different architectures. Many methods have used their own data sets and there are no generalized results on how those data sets interact with each other. A separate study would be needed to identify the advantages and disadvantages of these architectures as the differences between the architectures are quite large. Additionally, the study would be needed to assess how these algorithms work for different data sets and different quality images including the evaluation of computation time, learning speed and classification accuracy.

#### 4 Data sets for analysis

Although a standard databases are used, different investigators select the specific cases, different data sets and data augmentation techniques (Mitra et al., 2018), (Chen et al., 2015). The data sets used in recent studies are:

- RIM-1 r2 (WEB, e) database consists of 455 retinal fundus images where of 200 images are glaucoma affected and 255 images are normal.
- The ORIGA (WEB, d) database consists of 482 normal and 168 glaucoma fundus images. The ORIGA is an online retinal fundus image database for glaucoma analysis and research.
- The STARE (WEB, f) database consists of 400 eye fundus images. This database is the product of Structured Analysis of the Retina Project that was initiated in 1975 by Michael Goldbaum, M.D., at the University of California, San Diego.
- The dataset provided by the optic disc reading center of the European Glaucoma Prevention Study (EGPS) (The European Glaucoma Prevention Study Group, 2002). It contains 127 Optic disc photographs. A color slide scanner Minolta Dimage Dual III Film Slide Scanner has been used for the image digitalization. A cropping and resizing algorithms have been used to increase the speed of image preprocessing.
- The dataset provided by Kasturba Medical College, Manipal, India (KMC) (WEB, b) contains of 589 without glaucoma signs and 837 glaucoma images. It includes 294 normal and 418 glaucoma subjects. The images were captured using Zeiss FF



450 Fundus camera. The fundus images of this dataset can be used for diagnosis of various eye diseases like glaucoma, maculopathy, diabetic retinopathy (DR) and age related macular degeneration (AMD) (Acharya et al., 2015).

- The MESSIDOR (WEB, c) dataset is one of the biggest open-source dataset that consists of 1200 eye fundus images. The images were acquired using 3CCD camera on a Topcon TRC NW6 non-mydratic retinograph with a 45 field of view. As most of the original images have a blank space apart from the retina, they are cropped and resized (Mitra et al., 2018).
- The DRIVE (WEB, a) dataset consists of 40 images, where of 33 have no symptoms of diabetic retinopathy and 7 are identified as having a mild early diabetic retinopathy. The data were provided by a diabetic retinopathy screening program in The Netherlands. A Canon CR5 non-mydratic 3CCD camera with a 45 field of view has been used for the image acquisition.

The listed data sets RIM-1 r2, ORIGA, STARE, EGPS, KMC, MESSIDOR and DRIVE are publicly available and can be used in our further work. Also, Vilnius University has received a bioethics permit and is already starting to collect its data which will be publicly available to other researchers. Kaggle, SCES and the data set provided by the Abramoff and Suttrop-Schulten program are not available.

## 5 Conclusion and Discussion

In order to get acquainted with the latest work in automated glaucoma detection, the following tasks have been done:

- Literature survey;
- Algorithm analysis;
- Evaluation of the classification accuracy obtained by classical methods and neural networks;
- Review of the data sets that are publicly available and can be used for the future research;
- Neural network architectures analysis.

From the recent researches it is observed that most of the algorithms have been developed for a quite high quality images only and there are no algorithms that could work for a less quality images captured by the hand held cameras. The main goal of recent algorithms is to solve an image classification problem. Currently the overall achieved image classification accuracy ranges from 87.50% to 99.41%. However, due to different architectures, these results and the parameters extracted by the neural network for an image classification stage are difficult to interpret. So the purpose of our future work would be:

- The development of the algorithms that could handle different quality images obtained by different cameras;
- The performance of experiments with images of different quality and evaluate the impact they have on neural network learning;

- The link of the neural network to biomedical parameters to make the obtained results understandable;
- The advantages and disadvantages evaluation of the existing architectures;
- The evaluation of the impact of neural network architecture on classification results;
- The experiment on layers number and latent space depth.

## References

- Acharya, U. R., Ng, E. Y. K., Eugene, L. W. J., Noronha, K. P., Min, L. C., Nayak, K. P., Bhandary, S. V. (2015). Decision support system for the glaucoma using Gabor transformation, In: *ELSEVIER Biomedical Signal Processing and Control*, 18–26.
- Albert, D. M. (2018). *Encyclopedia Britannica: Blind-spot*, available at <https://www.britannica.com/science/blind-spot>.
- Albert, D. M. (2018). *Encyclopedia Britannica: Glaucoma*, available at <https://www.britannica.com/science/eye-disease/Glaucoma>.
- Chen, X., Xu, Y., Wong, D. W. K., Wong, T. Y., Liu, J. (2015). Glaucoma Detection based on Deep Convolutional Neural Network, In: *IEEE*, 715–718.
- Fu, H., Cheng, J., Xu, Y., Liu, J. (2019). Glaucoma Detection Based on Deep Learning Network in Fundus Image, In: *Springer Deep Learning and Convolutional Neural Networks for Medical Imaging and Clinical Informatics*, 119–137.
- Gajbhiye, G. O., Kamthane, A. N. (2015). Automatic Classification of Glaucomatous Images using Wavelet and Moment Feature, In: *IEEE*.
- Gayathri, R., Rao, Dr. P. Y., Aruna, S. (2014). Automated Glaucoma Detection System based on Wavelet Energy features and ANN, In *IEEE*, 2808–2812.
- Harangi, B., Hajdu, A. (2015). Detection of the optic disc in fundus images by combining probability models, In: *ELSEVIER Computers in Biology and Medicine*, 10–24.
- Hirota, M., Mizota, A., Mimura, T., Hayashi, T., Kotoku, J., Sawa, T., Inoue, K. (2020). Effect of color information on the diagnostic performance of glaucoma in deep learning using few fundus images, In: *Springer*.
- Hong, S.W., Koenigsman, H., Ren, R., Yang, H., Gardiner, S. K., Reynaud, J., Kinast, R. M., Mansberger, S. L., Fortune, B., Demirel, S., Burgoyne, C. F. (2018). Glaucoma Specialist Optic Disc Margin, Rim Margin, and Rim Width Discordance in Glaucoma and Glaucoma Suspect Eyes, In: *ELSEVIER American Journal Of Ophthalmology*, 65–76.
- Matsopoulos, G. K., Asvestas, P. A., Delibasis, K. K., Mouravliansky, N. A., Zeyen, T. G. (2008). Detection of glaucomatous change based on vessel shape analysis, In: *ELSEVIER Computerized Medical Imaging and Graphics*, 183–192.
- Mitra, A., Banerjee, P. S., Roy, Su., Roy, So., Setua, S. K. (2018). The region of interest localization for glaucoma analysis from retinal fundus image using deep learning, In: *ELSEVIER Computer Methods and Programs in Biomedicine*, 25–35.
- Mookiah, M. R. K., Acharya, U. R., Lim, C. M., Petznick, A., Suri, J. S. (2012). Data mining technique for automated diagnosis of glaucoma using higher order spectra and wavelet energy features, In: *ELSEVIER Knowledge-Based Systems*, 73–82.
- Niemeijer, M., Abràmoff, M. D., Ginneken, B. (2009). Fast detection of the optic disc and fovea in color fundus photographs, In: *ELSEVIER Medical Image Analysis*, 859–870.
- Quigley, H. A., Broman, A. T. (2006). The number of with glaucoma worldwide in 2010 and 2020, In: *Br. J. Ophthalmol.*, 262–267.
- Raghavendra, U., Gudigar, A., Bhandary, S. V., Rao, T. N., Ciaccio, E. J., Acharya, U. R. (2019). A Two Layer Sparse Autoencoder for Glaucoma Identification with Fundus Images, In: *Springer Journal of Medical Systems*, 43:299.

- Raghavendra, U., H. Fujita, S.V. Bhandary, A. Gudigar, J.H. Tan, U.R. (2018). Deep convolution neural network for accurate diagnosis of glaucoma using digital fundus images, In: *ELSEVIER Information Sciences*, 41–49.
- Singh, A. K., Mohan, A. (2019). Handbook of Multimedia Information Security: Techniques and Applications, In: *Springer*, 359–365.
- Staal, J. J., Abramoff, M. D., Niemeijer, M., Viergever, M. A., Van Ginneken, B. (2004). Ridge based vessel segmentation in color images of the retina, In: *IEEE Transactions on Medical Imaging*, 501–509.
- Stabingis, G., Bernatavičiūnė, J., Dzemyda, G., Paunksnis, A., Stabingienė, L., Treigys, P., Vaičiaitienė, R. (2018). Adaptive Eye Fundus Vessel Classification for Automatic Artery and Vein Diameter Ratio Evaluation, In: *INFORMATICA*, 757–771.
- Stabingis, G., Bernatavičienė, J., Dzemyda, G., Paunksnis, A., Treigys, P., Vaičiaitienė, R., Stabingienė, L. (2017). Automatization of eye fundus vessel width measurements, In: *Springer European Congress on Computational Methods in Applied Sciences and Engineering, Cham*, 787–796.
- Tham, Y. C., Li, X., Wong, T. Y., Quigley, H. A., Aung, T., Cheng, C. Y. (2014). Global prevalence of glaucoma and projections of glaucoma burden through 2040: A systematic review and meta-analysis, In: *Ophthalmology*, 2081–2090.
- The European Glaucoma Prevention Study Group (2002). The European Glaucoma Prevention Study: design and baseline description of the participants, In: *Ophthalmology*.
- WEB (a). *DRIVE Dataset*, available at <https://drive.grand-challenge.org/>.
- WEB (b). *Kasturba Medical College, Manipal, India Dataset*, available at <http://www.manipal.edu/Home/Pages/Welcome.aspx>.
- WEB (c). *MESSIDOR Dataset*, available at <http://messidor.crihan.fr/>.
- WEB (d). *ORIGA Dataset*, available at [https://drive.google.com/drive/folders/1VPCvVsPgrfPNI1932xgU3XC\\_WFLUsXJR?usp=sharing](https://drive.google.com/drive/folders/1VPCvVsPgrfPNI1932xgU3XC_WFLUsXJR?usp=sharing).
- WEB (e). *RIM-1 r2 Dataset*, available at <http://medimrg.webs.ull.es/research/downloads/>.
- WEB (f). *STARE Dataset*, available at <http://cecas.clemson.edu/~ahoover/stare/>.
- Wu, Q., Cheddad, A. (2019). Segmentation-based Deep Learning Fundus Image Analysis, In: *IEEE 2019 Ninth International Conference on Image Processing Theory, Tools and Applications (IPTA)*.

Received August 18, 2020 , revised October 20, 2020, accepted November 9, 2020